

This Page Is Inserted by IFW Operations
and is not a part of the Official Record

BEST AVAILABLE IMAGES

Defective images within this document are accurate representations of the original documents submitted by the applicant.

Defects in the images may include (but are not limited to):

- BLACK BORDERS
- TEXT CUT OFF AT TOP, BOTTOM OR SIDES
- FADED TEXT
- ILLEGIBLE TEXT
- SKEWED/SLANTED IMAGES
- COLORED PHOTOS
- BLACK OR VERY BLACK AND WHITE DARK PHOTOS
- GRAY SCALE DOCUMENTS

IMAGES ARE BEST AVAILABLE COPY.

**As rescanning documents *will not* correct images,
please do not report the images to the
Image Problem Mailbox.**

STIC-ILL

2/05/14

From: Canella, Karen
Sent: Wednesday, May 14, 2003 3:05 PM
To: STIC-ILL
Subject: ill order 09/230,955

445776

Art Unit 1642 Location 8E12(mail)

Telephone Number 308-8362

Application Number 09/230,955

1. American Journal of Pathology:
1993 Feb, 142(2):403-412
1993, 143(4):1150-1158
1984, 114(3):454-460
1996, 148(3):865-875
1965 Sep, Vol. 44, pp. 280-282
2. Cancer Research, 1993 May 15, 53(10 suppl):2287-2299
3. Cancer epidemiology, biomarkers and Prevention, 1996 Jul, 5(7):549-557
4. Lab Investigation:
1980, 42(1):91-96
1988, 58(2):141-149
5. Gynecol Oncol, 1982, 13(1):58-66
6. International Journal of Gynecological Pathology:
1985, 4(4):300-313
1986, 5(2):151-162
1992, 11(1):24-29
7. Differentiation:
1986, 31(3):191-205
1988, 39(3):185-196
8. Cancer (Phila), 1989, 63(7):1337-1342
9. Cancer Res, 1990, 50(16):5143-5152
10. Virchows Arch B Cell Pathol Incl Mol Pathol, 1987, 54 (2):98-110
11. Acta Histochemica et Cytochemica:
1994, 27(3):251-257
1996, 29(1):51-56
12. Archives of Gynecology and Obstetrics, 1989, 246(4):233-242
13. Clin Lab Med, 1995 Sep, 15(3):727-742
14. Clin Obstet Gynaecol, 1984 Apr, 11 (1):5-23

COMPLETED

1035049

IMMUNOHISTOCHEMICAL APPROACHES TO DIAGNOSIS IN GYNECOLOGIC PATHOLOGY

Jay H. Beckstead, MD

Immunohistochemical techniques have become widely used in many areas of surgical pathology in recent years. These procedures can provide practical diagnostic information in many areas including gynecologic pathology. The following discussion is organized into sections by major anatomic areas of gynecologic interest. Within each section, specific pathologic questions approachable by immunohistochemical studies are discussed. The scope of this review is limited to relatively practical questions that may be encountered by a practicing pathologist and to commercially available antibodies applicable to paraffin-embedded tissue sections. Given the above parameters, a description of the reagents that may be applicable to the question is presented. This is not intended to imply that all of the reagents need to be applied in each case. Often a single, carefully selected pair of antibodies is completely sufficient to answer the pathologic question. In general, the use of antibodies in pairs serves as an important control in diagnostic interpretation.

VULVA

Paget's Disease Versus Melanoma

This is a relatively straightforward diagnostic problem by immunohistochemical techniques. The malignant epithelial cells of Paget's dis-

From the [Department of Pathology, Oregon Health Sciences University, Portland] Oregon [G. H. S.]

CLINICS IN LABORATORY MEDICINE

VOLUME 15 • NUMBER 3 • SEPTEMBER 1995

727

ease express the keratins of simple epithelium (Ker 7, 8, 18, 19).⁵² Because the normal vulvar epithelium is similar to the skin expressing Ker 1, 5, 10, and 14,^{53, 54} staining with an antibody to low-molecular weight keratins such as CAM 5.2 (Ker 8, 18, 19) will reveal the Paget's cells in stark contrast to the surrounding negative epidermis (Fig. 1). The same cells will often be positive with antibodies to tumor-associated proteins, including carcinoembryonic antigen (CEA) and the tumor-associated glycoprotein-72 (B72.3), and negative with the antigens commonly expressed by melanomas, S-100 protein, and the melanoma-specific antigen HMB-45.⁵⁹ Melanomas typically are positive with both S-100 and HMB-45 but lack cytokeratin. However, some melanomas may show reactions with low-molecular weight keratins.⁴⁹

Classification of Vulvar Intraepithelial Neoplasia

Classification of vulvar intraepithelial neoplasia (VIN) is based primarily on morphologic examination, although there are changes in the patterns of keratin expression in this tissue with dysplasia as determined by immunohistochemistry that may be a useful adjunct to diagnosis. The typical keratins expressed in the vulva are 1, 5, 10, and 14^{53, 54}; however, these shift dramatically in VIN.²¹ Staining with the antibody AE1 (Ker 10, 13, 14, and 19) is confined to the basal layer of the normal

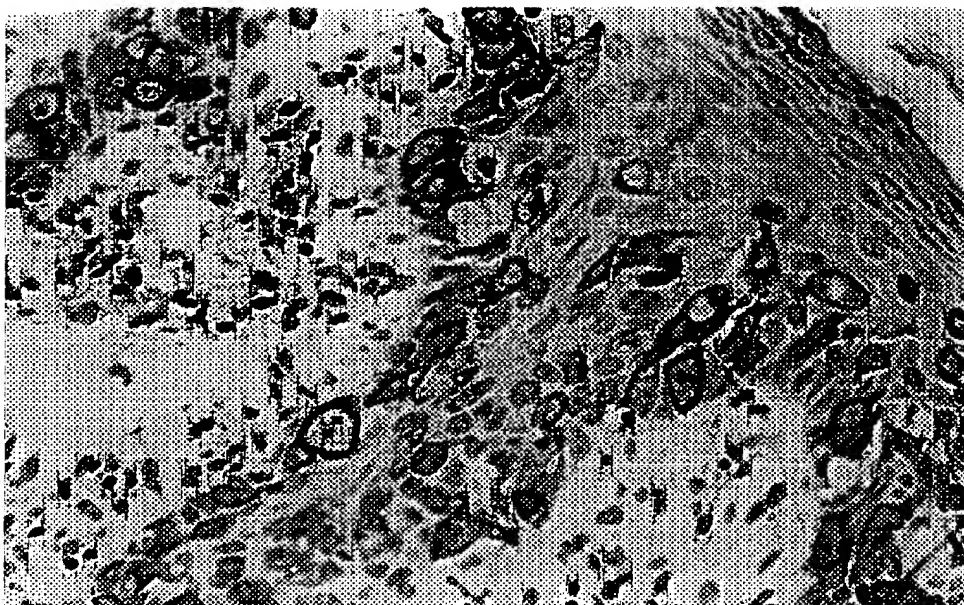

Figure 1. A biopsy of the vulva showing Paget's disease. The malignant cells are strongly labeled by the antibody CAM 5.2, which stains low molecular weight keratins. The surrounding epidermis is negative.

vulvar. e
expresse
through
ences in
separati
of AE2 (molecula
in basali
carcinom

Separati Squamo

Verr
be differ
site. The
cocktail
that may
particula
uniform
carcinom

Prognos

Altho
and there
that its u
Expressio
noma of t
mas expr
antigen fi

CERVIX

Cervical Carcinoma

The
ration fro
nohistoch
be valuab
squamous
33, 71-72 The
absent fro
however,

19).⁵² Because
sing Ker 1, 5,
weight kera-
cells in stark
he same cells
proteins, in-
associated gly-
ommonly ex-
specific antigen
10 and HMB-
low reactions

is based pri-
anges in the
is determined
to diagnosis.
, and 14^{53, 54};
the antibody
of the normal



cells are strongly
eratin. The sur-

vulvar epithelium; however, in VIN 1 and 2, AE1 staining becomes expressed in the mature layers of epithelium. In VIN 3, AE1 is expressed throughout the epithelium. Warty and basaloid VIN 3 show some differences in the expression of keratins that may be useful in confirming the separation of these two lesions. Warty VIN 3 shows a patchy distribution of AE2 (Ker 1, 2, and 10), whereas basaloid VIN 3 is negative. The low molecular weight keratins, detected by CAM 5.2, are expressed focally in basaloid VIN 3, but not in other forms of VIN or in squamous carcinomas of the vulva.

Separation of Verrucous and Well-Differentiated Squamous Carcinoma

Verrucous carcinomas of the vulva rarely metastasize and should be differentiated from well-differentiated squamous carcinomas at this site. The pattern of keratin distribution with the broad spectrum keratin cocktail AE1/AE3 (Ker 1-8, 10, 13-16, 19) can provide additional data that may be useful in confirming the initial morphologic impression, particularly in biopsy material. Verrucous carcinomas typically show a uniform distribution of AE1/3 throughout the lesion, whereas squamous carcinomas show a patchy distribution of these keratins.⁷

Prognosis in Squamous Carcinoma of the Vulva

Although the use of specific antigenic determinants as prognostic and therapeutic markers is a relatively recent phenomenon, it is likely that its use will increase as clinicopathologic correlations are established. Expression of keratin 10 may have prognostic value in squamous carcinoma of the vulva. Ivanyi and colleagues³² found that squamous carcinomas expressing keratin 10 did not recur; lesions that did not express the antigen frequently recurred.

CERVIX

Cervical Intraepithelial Neoplasia and Squamous Carcinoma

The grading of cervical intraepithelial neoplasia (CIN) and its separation from invasive squamous carcinoma can often be difficult. Immunohistochemistry can provide some additional data that may sometimes be valuable. CIN shows a keratin pattern similar to that of immature squamous metaplasia with expression of keratins 5, 13, 14, and 17.^{27, 33, 70-72} The keratins labeled by CAM 5.2 (Ker 8, 18, 19) are thus usually absent from CIN 1 and 2, and are very infrequently detected in CIN 3; however, they are strongly expressed by invasive squamous CA (Fig.

2).⁶⁴ Many different keratins have been reported with invasive cervical squamous carcinomas.^{54, 71} However, some authors have noted distinctions between keratinizing carcinomas that usually express keratins 4, 10, and 17 while the same proteins are very infrequently present in nonkeratinizing carcinomas.³³

There have been several studies that have suggested some diagnostic or prognostic use for CEA in squamous lesions of the cervix, although these remain somewhat controversial. CEA may be positive in squamous metaplasia and CIN I, although the normal squamous cells of the cervix are negative. One study found that the presence of keratin 8 and CEA was associated with a more aggressive clinical course.¹⁶ CIN 3 and invasive squamous cell carcinoma are usually positive with CEA (Fig. 3),⁴⁶ but CEA positively has not proven to be valuable in predicting progression of CIN.⁴³ Estrogen (ER) and progesterone receptors (PR) (PR more frequently) may be expressed in squamous carcinomas of the cervix, but appear to have no prognostic or therapeutic significance.^{17, 38, 44, 52, 69} Receptor positivity, however, may be useful in confirming a cervical origin for a squamous carcinoma.

Identification of Early Invasion

Although morphologic recognition of invasion is generally sufficient for diagnosis, immunohistochemistry can provide supportive informa-



Figure 2. A biopsy of the cervix showing normal cervical epithelium overlying an invasive squamous carcinoma. The malignant cells are labeled strongly by the antibody CAM 5.2. The normal mucosa shows only basal layer staining.

Figure 3
positive

tion in
fication
tent sw
change
the site
collage
in the c
tumors

ENDO

Diagn

Ad
of a sir
14, and
keratin
mas of
ing poc
En
from er
in biop
marker

isive cervical
noted distinc-
s keratins 4,
y present in

me diagnos-
vix, although
in squamous
of the cervix
18 and CEA
CIN 3 and
th CEA (Fig.
n predicting
tors (PR) (PR
omas of the
nificance.^{17, 38}
confirming a

illy sufficient
ive informa-



ying an invasive
libody CAM 5.2.

Figure 3. A cervical biopsy showing CIN III. The abnormal squamous cells are strongly positive with antibody to CEA, whereas the adjacent endocervical cells are negative.

tion in difficult cases. Any broad-spectrum keratin can aid in the identification of infiltrating tumor cells and, as noted above, there is a consistent switch to the expression of keratins 8 and 18 with invasion. Another change is the induction of smooth muscle actin in the stromal cells at the site of invasion.¹¹ Changes in the basement membrane (laminin and collagen type IV)²⁰ have not proven to be of significant practical value in the diagnosis of early invasion because of the ability of many invasive tumors to produce basement membrane.

ENDOCERVIX

Diagnosis of Endocervical Adenocarcinoma

Adenocarcinomas of the endocervix show the typical keratin profile of a simple epithelium (Ker 7, 8, 18, 19).⁵⁴ Small amounts of keratins 4, 14, and 17 have also been observed.^{33, 54, 71} These lesions do not express keratins 5 and 6, which are commonly expressed in squamous carcinomas of the cervix. These phenotypic differences may be useful in separating poorly differentiated adenocarcinomas from squamous carcinomas.

Endocervical adenocarcinomas often can be difficult to separate from endometrial adenocarcinomas by morphologic criteria, particularly in biopsy specimens. There are, however, some immunohistochemical marker differences that may assist in this differential diagnosis. Tumors

of endocervical origin commonly are vimentin-negative and CEA-positive (Fig. 4A), while those of endometrial origin are vimentin-positive and CEA-negative (Fig. 4B).^{15, 56}

ENDOMETRIUM

Diagnosis of Endometrial Adenocarcinoma

As noted above, carcinomas of endometrial origin commonly coexpress vimentin and keratins,^{48, 63} typically keratins 7, 8, 18, and 19^{13, 54} and lesser amounts of the stratification-related keratins 5, 6, 10, 11, 13, 14, 16, and 17.⁵⁶ Stratification-related proteins are rarely expressed in adenocarcinomas of the gastrointestinal (GI) tract, kidney, or breast. This may be a useful differential consideration when tumors from these sources must be ruled out. The presence of keratin 7 can also be of some differential importance because it is seldom present in tumors of the lower GI tract.⁶⁵ Scattered cells positive with antibodies against glial fibrillary acidic protein (GFAP) have been reported in both endometrial and ovarian adenocarcinomas.⁵⁶ Because expression of these proteins is extremely rare outside the nervous system, this may serve as a clue to a gynecologic origin.

Prognosis in Endometrial Carcinoma

ER and PR status, particularly PR, demonstrates a good correlation with level of differentiation, prognosis, and response to hormonal therapy in endometrial adenocarcinomas,^{5, 9, 10, 26, 36} but the use of these data has not been widespread. Discordant data from metastatic and primary sites suggest that multiple sites should be tested for effective results.⁶⁸

Diagnosis of Endometrial Stromal Sarcoma

Endometrial stromal sarcomas may occasionally be difficult to separate from anaplastic carcinomas by morphologic criteria alone. Immunohistochemistry may be helpful in this differential. These mesenchymal tumors typically show strong vimentin positivity and very little keratin, in contrast to carcinomas,⁴⁰ although it is clear that small amounts of low-molecular weight keratins may be expressed by scattered tumor cells in these malignancies.^{22, 25} Although both the normal endometrial stroma and stromal sarcomas express markers of muscle differentiation (muscle specific actin, smooth muscle actin, desmin), staining is usually focal.²⁵

Low-grade endometrial stromal sarcomas often express the ER, but this is rare in high-grade tumors.^{60, 75} The presence of ERs has some value in predicting a response to therapeutic hormonal manipulation.



Figure 4. , with an adjacent s to an endometrial adenocarcinoma an

d CEA-positive
ntin-positive

monly coex-
3, and 19^{13, 54}
6, 10, 11, 13,
expressed in
r breast. This
from these
o be of some
umors of the
against glial
endometrial
e proteins is
as a clue to a

d correlation
rmonal ther-
of these data
and primary
e results.⁶⁸

icult to sepa-
ne. Immuno-
nesenchymal
little keratin,
amounts of
tered tumor
endometrial
ifferentiation
ng is usually

s the ER, but
Rs has some
nipulation.



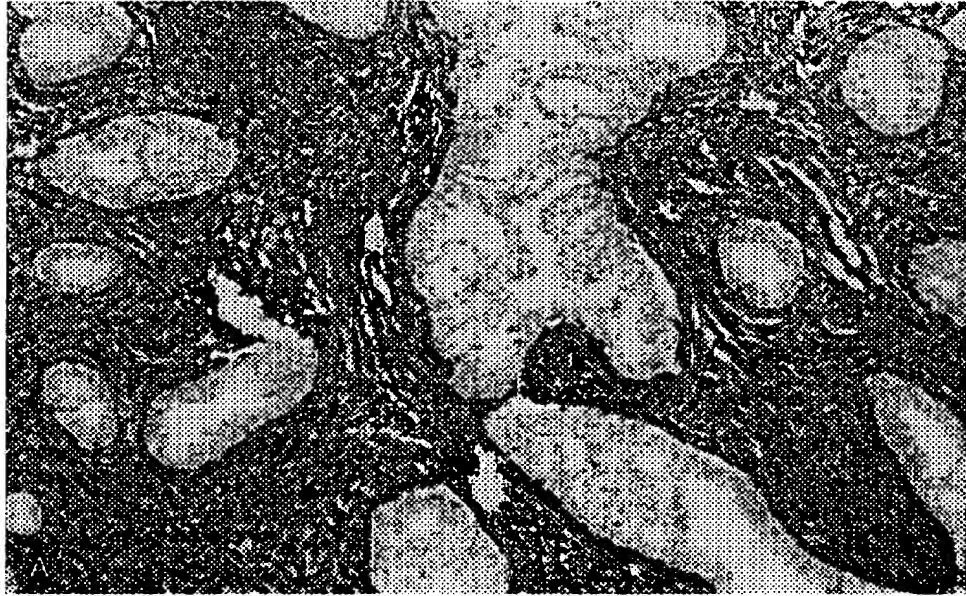

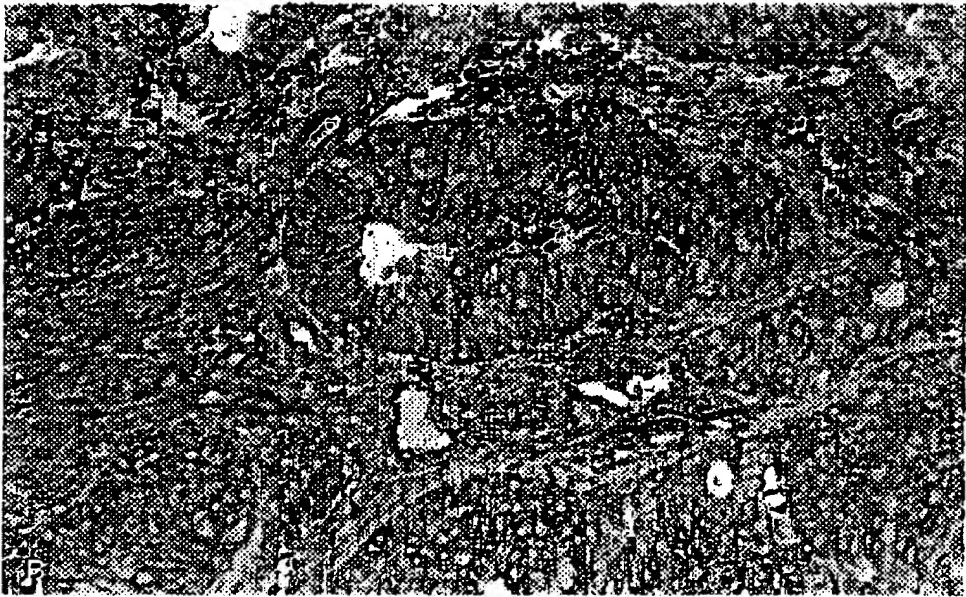

Figure 4. A, Section from a moderately differentiated endocervical adenocarcinoma stained with an antibody to vimentin. The adenocarcinoma is completely negative whereas the adjacent stroma show strong labeling. Compare this result with the same marker applied to an endometrial adenocarcinoma in B, which shows a section from a moderately differentiated endometrial adenocarcinoma stained with an antibody to vimentin. Both the adenocarcinoma and the adjacent stroma show strong labeling.

Diagnosis of Mixed Mesodermal Tumors

Malignant mixed mesodermal tumors are complex tumors that may show a variety of differentiation pathways. Although these have been traditionally approached morphologically, immunohistochemistry may aid in recognition of the specific mesenchymal elements such as leiomyosarcoma or rhabdomyosarcoma in these tumors.^{2, 4, 63, 66, 67}

UTERUS

Diagnosis of Smooth Muscle Tumors

Analysis of intermediate filament proteins is rarely necessary in the diagnosis of smooth muscle tumors in the uterus. In some cases, confirmation of smooth muscle origin with antibodies to desmin or smooth muscle actin may be useful.³ Importantly, occasional cells in these neoplasms may express low-molecular weight keratins.^{8, 28, 62}

FALLOPIAN TUBE AND OVARY

Diagnosis and Classification of Ovarian Adenocarcinoma

Tumors derived from the surface epithelium of the ovary generally express simple epithelial keratins (keratin 7, 8, and 19).^{54, 58, 63, 78} Endometrioid carcinomas differ from serous tumors in their expression of keratins 4, 5, and 13,⁵⁶ an indication of the potential for squamous differentiation. Most ovarian adenocarcinomas coexpress vimentin with keratin.^{48, 56, 63} The major exceptions to this rule are mucinous tumors and Brenner tumors.⁷⁸

Serous ovarian tumors are among the relatively small group of epithelial malignancies that may express the S-100 protein (tumors of breast and salivary gland origin are the other common ones).⁴² Although CEA is often positive in mucinous tumors and may be seen in serous, endometrioid, and clear cell tumors, the patchy focal nature of the staining contrasts with the strong diffuse staining typical of gastrointestinal carcinomas.^{23, 29}

Small amounts of alpha-fetoprotein (AFP) are relatively common in ovarian embryonal carcinomas and endodermal sinus tumors. This positivity usually appears as scattered cells or clusters of cells. This may be of help in separating endodermal sinus tumors from clear cell adenocarcinomas, which generally lack AFP. In addition, clear cell carcinomas often express the hematopoietic marker CD15, which is rare in yolk sac tumors.⁸⁰

Ovarian hepatoid carcinomas are AFP-positive.³¹ AFP is also occasionally reported in other tumors of gynecologic origin.^{37, 45}

Separation of Other Ad

Altho
of gynec
impossible
can prov
endometr
exception
commonly
and biliar
a gynecol
HAM56, a
those aris
carcinoma
point. Stat
is very un
Place
carcinoma
6), and ov
tumors, w
CA-125
of gynecol



Figure 5. A
with the an
surface of th

Separation of Gynecologic Adenocarcinomas from Other Adenocarcinomas

Although separation of adenocarcinomas of other sites from tumors of gynecologic origin may be of significant clinical value, it is often impossible on morphologic grounds. Immunohistochemical reactions can provide significant help in this regard. Adenocarcinomas of the endometrium and ovary are negative with cytokeratin 20, with the exception of some mucinous carcinomas of the ovary. This keratin is commonly expressed in adenocarcinomas of colonic, pancreatic, gastric, and biliary tract origin.⁵⁵ Thus, positivity with this marker suggests that a gynecologic primary is much less likely. Another useful marker is HAM56, a macrophage marker that stains many adenocarcinomas except those arising in the digestive tract.^{24, 79} Most ovarian and endometrial carcinomas are positive (Fig. 5), which serves as a useful differential point. Staining with keratin 7 is typical of ovarian adenocarcinoma, but is very uncommon in the GI tract.⁶⁵

Placental alkaline phosphatase (PLAP) is often noted in gynecologic carcinomas, including tumors of cervical, endocervical, endometrial (Fig. 6), and ovarian origin.¹⁸ However, it is not commonly expressed by other tumors, with the exception of those of germ cell origin.

CA-125 is an oncofetal antigen commonly expressed in tumors of gynecologic origin, particularly those of ovarian, endometrial, and

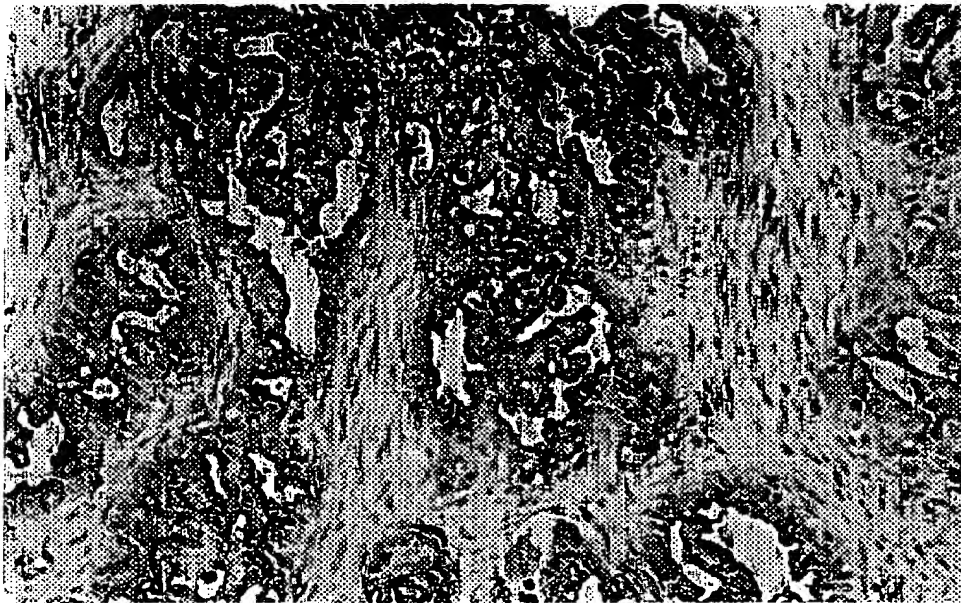

Figure 5. A section from a moderately differentiated endometrial adenocarcinoma stained with the antibody HAM 56. The adenocarcinoma shows strong labeling on the apical surface of the malignant glands.



Figure 6. A section from a poorly differentiated ovarian adenocarcinoma stained with antibody to PLAP. The adenocarcinoma shows patchy but definite labeling on the malignant glands.

endocervical origin. It is most frequently positive in serous tumors of the ovary (Fig. 7). Unfortunately, it can also be expressed by adenocarcinomas of other origins. In addition, it can be expressed by hyperplastic cells,⁶¹ further limiting its diagnostic usefulness. In patients whose serum CA-125 levels were not assessed in a timely manner, demonstration of the protein immunohistochemically in a tumor may be important to determine the value of serum levels in follow-up.

B72.3 is a monoclonal antibody to a tumor associated glycoprotein, although it is occasionally expressed in benign cells.⁷⁴ Adenocarcinomas of endocervical, endometrial, and ovarian origin are commonly positive with this marker as are adenocarcinomas of the GI tract and lung. B72.3 has been particularly useful in the evaluation of peritoneal cytology specimens because it is negative in mesothelial cells.⁷³

The presence of nuclear staining with the estrogen receptor is a strong predictor of gynecologic or breast origin because the only other tumors commonly positive for this marker are those of the thyroid.¹⁹

Sex Cord-Stromal Tumors

The transitional cell nests of Brenner tumor express keratins 10 and 11⁴¹ and are negative with vimentin.⁷⁸ Brenner tumors are the only sex cord-stromal tumors that often express CEA.³⁴ Granulosa cell tumors are



Figure 7. A section from a poorly differentiated ovarian adenocarcinoma stained with antibody to PLAP. The adenocarcinoma shows patchy but definite labeling on the malignant glands.

vimentin. Epithelial keratin from a the the cord-stromal keratin smooth rare ov only in

Diagnostic

Al reporte in mal-embryc usually gonad- germ c PLAP i a differ also be origin.

Figure 6. A section from a serous ovarian adenocarcinoma stained with an antibody against CA-125. The tumor cells show strong labeling of their apical surfaces.

is tumors of
adenocarci-
hyperplastic
whose serum
onstration of
important to

glycoprotein,
ocarcinomas
only positive
lung. B72.3
eal cytology

ceptor is a
e only other
thyroid.¹⁹

atins 10 and
the only sex
ll tumors are

Figure 7. A section from a serous ovarian adenocarcinoma reacted with an antibody against CA-125. The tumor cells show strong labeling of their apical surfaces.

vimentin-positive, but generally fail to express keratin in fixed tissue.^{50, 51} Epithelial membrane antigen (EMA) is also negative.¹² The absence of keratin may occasionally be useful in separating a granulosa cell tumor from a poorly differentiated carcinoma. In granulosa-theca cell tumors, the thecal component expresses both keratin and vimentin.⁷⁷ In sex cord-stromal tumors, vimentin is expressed, although small amounts of keratin may also be seen.⁷⁷ Thecoma-fibroma tumors do not express smooth muscle actin, which may be useful for separating them from the rare ovarian leiomyomas.¹⁴ Leydig cell tumors express vimentin as their only intermediate filament protein.⁵¹

Diagnosis of Germ Cell Tumors

Although limited studies on ovarian germ cell tumors have been reported, the results show a general concordance with similar tumors in males. Dysgerminomas generally do not express keratin, whereas embryonal carcinomas, endodermal sinus tumors, and choriocarcinomas usually express the keratins of simple epithelia.^{50, 51} Human chorionic gonadotropin (hCG) can be identified in trophoblastic cells in many germ cell tumors,³⁰ although it is usually not of diagnostic significance. PLAP is commonly expressed in germ cell tumors and may be useful in a differential diagnosis; however, it should be remembered that it can also be present in other carcinomas, particularly those of gynecologic origin.^{18, 47}

PLACENTA

Separation of Decidual Cells from Trophoblasts

All trophoblastic cells express the keratins of simple epithelium (keratins 8, 18, and 19), whereas decidual cells, despite their epithelial-like appearance, do not.³⁵ The trophoblastic cells in hydatidiform moles demonstrate the same pattern of keratin expression.⁵¹ Trophoblasts are also positive with human placental lactogen (hPL).⁶ Placental site trophoblastic tumors are generally diffusely positive for keratin and hPL, with focal positivity with hCG. These same markers may occasionally be useful in the identification of trophoblasts to rule out an ectopic pregnancy.

Diagnosis of Complete Mole

Human chorionic gonadotropin can be helpful in separating partial mole that expresses hCG moderately early in gestation but shows only weak positivity after 13 to 14 weeks. This contrasts with the strong expression observed in complete moles regardless of gestational age.⁶ Another marker useful in separating partial from complete mole is hPL, which is strongly positive in partial mole but only weakly positive in complete mole.^{6, 39} PLAP may also be useful, as it becomes increasingly positive with gestational age in partial moles, but is only weakly expressed in complete mole.⁶

Confirmation of Small Cell Carcinoma

Small cell carcinomas with "neuroendocrine" features can occur in the cervix, endometrium, or ovary. In some situations, it may be useful to confirm this morphologic impression by demonstrating positivity with a neuroendocrine marker.^{1, 76}

References

1. Ambros RA, Park JS, Shah KV, et al: Evaluation of histologic, morphometric, and immunohistochemical criteria in the differential diagnosis of small cell carcinomas of the cervix with particular reference to human papillomavirus types 16 and 18 [published erratum appears in *Mod Pathol* 5:40, 1992]. *Mod Pathol* 4:586-593, 1991
2. Auerbach HE, LiVolsi VA, Merino MJ: Malignant mixed mullerian tumors of the uterus. An immunohistochemical study. *Int J Gynecol Pathol* 7:123-130, 1988
3. Azumi N, Ben-Ezra J, Battifora H: Immunophenotypic diagnosis of leiomyosarcomas and rhabdomyosarcomas with monoclonal antibodies to muscle-specific actin and desmin in formalin-fixed tissue. *Mod Pathol* 1:469-474, 1988
4. Bonazzi del Poggetto C, Virtanen I, Lehto VP, et al: Expression of intermediate filaments in ovarian and uterine tumors. *Int J Gynecol Pathol* 1:359-366, 1983
5. Borazja: measur
6. Brescia: Gyneco gonado of comp
7. Brisigot: patholo 1989
8. Brown: and sm
9. Carcang: estrogen noma. I
10. Chamb: estrogen noma. I and sur
11. Cintorir: actin in Cancer
12. Costa M: granul: Hum Pa
13. Czernot: neoplas tumor d
14. Czernot: SM acti neoplas
15. Dabbs I: cervical 10:568-5
16. Dallenb: Invasive 187:36-4
17. Darn: progeste 38:216-2
18. Davies J: (NDOG: 78:899-9
19. Deaman: a predi 1:188-19
20. Ehrman: and type 72:257-2
21. Esqui: neoplast cell carc
22. Farhood: Pathol 2
23. Fleuren: tumors.
24. Fowler I: noembry primary 1994

epithelium
in epithelial-
liform moles
hoblasts are
site tropho-
d hPL, with
asionally be
ctopic preg-

ating partial
shows only
the strong
ational age.⁶
mole is hPL,
y positive in
increasingly
weakly ex-

can occur in
ay be useful
ig positivity

phometric, and
l carcinomas of
6 and 18 [pub-
93, 1991
tumors of the
, 1988
iomyosarcomas
cific actin and

of intermediate
6, 1983

5. Borazjani G, Twiggs LB, Leung BS, et al: Prognostic significance of steroid receptors measured in primary metastatic and recurrent endometrial carcinoma. *Am J Obstet Gynecol* 161:1253-1257, 1989
6. Brescia RJ, Kurman RJ, Main CS, et al: Immunocytochemical localization of chorionic gonadotropin, placental lactogen, and placental alkaline phosphatase in the diagnosis of complete and partial hydatidiform moles. *Int J Gynecol Pathol* 6:213-229, 1987
7. Brisigotti M, Moreno A, Murcia C, et al: Verrucous carcinoma of the vulva. A clinico-pathologic and immunohistochemical study of five cases. *Int J Gynecol Pathol* 8:1-7, 1989
8. Brown DC, Theaker JM, Banks PM, et al: Cytokeratin expression in smooth muscle and smooth muscle tumors. *Histopathol* 11:477-486, 1987
9. Carcangiu MI, Chambers JT, Voynick IM, et al: Immunohistochemical evaluation of estrogen and progesterone receptor content in 183 patients with endometrial carcinoma. Part I: Clinical and histologic correlations. *Am J Clin Pathol* 94:247-254, 1990
10. Chambers JT, Carcangiu ML, Voynick IM, et al: Immunohistochemical evaluation of estrogen and progesterone receptor content in 183 patients with endometrial carcinoma. Part II: Correlation between biochemical and immunohistochemical methods and survival. *Am J Clin Pathol* 94:255-260, 1990
11. Cintonino M, Bellizzi de Marco E, Leoncini P, et al: Expression of alpha-smooth-muscle actin in stromal cells of the uterine cervix during epithelial neoplastic changes. *Int J Cancer* 47:843-846, 1991
12. Costa MJ, DeRose PB, Roth LM, et al: Immunohistochemical phenotype of ovarian granulosa cell tumors: Absence of epithelial membrane antigen has diagnostic value. *Hum Pathol* 25:60-66, 1994
13. Czernobilsky B, Moll R, Franke WW, et al: Intermediate filaments of normal and neoplastic tissues of the female genital tract with emphasis on problems of differential tumor diagnosis. *Pathol Res Pract* 179:31-57, 1984
14. Czernobilsky B, Shezen E, Lifschitz-Mercer B, et al: Alpha smooth muscle actin (alpha-SM actin) in normal human ovaries, in ovarian stromal hyperplasia and in ovarian neoplasms. *Virchows Arch B Cell Pathol* 57:55-61, 1989
15. Dabbs DJ, Geisinger KR, Norris HT: Intermediate filaments in endometrial and endocervical carcinomas. The diagnostic utility of vimentin patterns. *Am J Surg Pathol* 10:568-576, 1986
16. Dallenbach-Hellweg G, Lang G: Immunohistochemical studies on uterine tumors. I. Invasive squamous cell carcinomas of the cervix and their precursors. *Pathol Res Pract* 187:36-43, 1991
17. Darne J, Soutter WP, Ginsberg R, et al: Nuclear and "cytoplasmic" estrogen and progesterone receptors in squamous cell carcinoma of the cervix. *Gynecol Oncol* 38:216-219, 1990
18. Davies JO, Davies ER, Howe K, et al: Practical application of monoclonal antibody (NDOG2) against placental alkaline phosphatase in ovarian cancer. *J Roy Soc Med* 78:899-905, 1985
19. Deamant FD, Pombo MT, Battifora H: Estrogen receptor immunohistochemistry as a predictor of site of origin in metastatic breast cancer. *Appl Immunohistochem* 1:188-192, 1993
20. Ehrmann RL, Dwyer IM, Yavner D, et al: An immunohistochemical study of laminin and type IV collagen distribution in carcinoma of the cervix and vulva. *Obstet Gynecol* 72:257-262, 1988
21. Esquiús J, Brisigotti M, Matias-Guiu X, et al: Keratin expression in normal vulva, non-neoplastic epithelial disorders, vulvar intraepithelial neoplasia, and invasive squamous cell carcinoma. *Int J Gynecol Pathol* 10:341-355, 1991
22. Farhood AI, Abrams J: Immunohistochemistry of endometrial stromal sarcoma. *Hum Pathol* 22:224-230, 1991
23. Fleuren GJ, Nap M: Carcinoembryonic antigen in primary and metastatic ovarian tumors. *Gynecol Oncol* 30:407-415, 1988
24. Fowler LJ, Maygarden SJ, Novotny DB: Human alveolar macrophage-56 and carcinoembryonic antigen monoclonal antibodies in the differential diagnosis between primary ovarian and metastatic gastrointestinal carcinomas. *Hum Pathol* 25:666-670, 1994

- antigen in
7:475-485,
47. McLaughlin, J. L. and
in cervical
48. McNutt M, and
human ep
49. Miettinen
The comm
50. Miettinen
ovaries and
Pathol 2:64
51. Miettinen
cord-strom
proteins. A
52. Moll I, Mc
from those
53. Moll R, Fra
expression
54. Moll R, La
neoplasms
55. Moll R, Lo
nostic mar
56. Moll R, P
proteins, in
Hum Path
57. Mosny DS
receptors i
Oncol 35:3
58. Nagle RB,
keratins in
31:1010-10
59. Nagle RB,
extramam
1985
60. Navarro D
estrogen re
hormone r
61. Neunteufel
during the
Lett 48:77-
62. Norton AJ
reactive w
biochemica
Histopatho
63. Puts J, Mo
filament p
Gynecol Pa
64. Raju GC: E
thol 12:437
65. Ramaekers
in the diff
66. Ramaekers
the different
19:347-353,
67. Ramaekers
by analysis
68. Runowicz C
status in p

study of normal
smooth muscle

steroid hormone
carcinoma of the

squamous metaplasia

cytokeratins of
in vitro and in

localization of
p16 and DD9. Br

cases including
in situ Histopathol

described tumor.

studies recognizing
in-embedded tis-
sue, 1989

studies in carcinomas
diagnosis. Cancer

neoplasms. Int J

of fetal cells at
ns, vimentin and

studies in endometrial

carcinoma producing

analysis of estrogen
receptor DNA in
tissue, 1991

analysis of placental
trophoblastic tumors,
trophoblastic tumor.

histological study of an
atypical stromal sarco-

analysis of cytokeratin
in situ, 1990

analysis. A comparative
study, 1991

analysis of carcinoembry-
onic antigen, 1986

analysis of progesterone
receptor. Gynecol Oncol

analysis of endometrial adenocarci-

analysis of carcinoembryonic

antigen in intra-epithelial and invasive squamous carcinoma of the cervix. *Histopathol* 7:475-485, 1983

47. McLaughlin PJ, Warne PH, Hutchinson GE, et al: Placental-type alkaline phosphatase in cervical neoplasia. *Br J Cancer* 55:197-201, 1987
48. McNutt MA, Bolen JW, Gown AM, et al: Coexpression of intermediate filaments in human epithelial neoplasms. *Ultrastruct Pathol* 9:31-43, 1985
49. Miettinen M, Franssila K: Immunohistochemical spectrum of malignant melanoma. The common presence of keratins. *Lab Invest* 61:623-628, 1989
50. Miettinen M, Lehto VP, Virtanen I: Expression of intermediate filaments in normal ovaries and ovarian epithelial, sex cord-stromal, and germinal tumors. *Int J Gynecol Pathol* 2:64-71, 1983
51. Miettinen M, Wahlstrom T, Virtanen I, et al: Cellular differentiation in ovarian sex-cord-stromal and germ-cell tumors studied with antibodies to intermediate-filament proteins. *Am J Surg Pathol* 9:640-651, 1985
52. Moll I, Moll R: Cells of extramammary Paget's disease express cytokeratins different from those of epidermal cells. *J Invest Dermatol* 84:3-8, 1985
53. Moll R, Franke WW, Schiller DL, et al: The catalog of human cytokeratins: Patterns of expression in normal epithelia, tumors, and cultured cells. *Cell* 31:11-24, 1982
54. Moll R, Levy R, Czernobilsky B, et al: Cytokeratins of normal epithelia and some neoplasms of the female genital tract. *Lab Invest* 49:599-610, 1983
55. Moll R, Lowe A, Laufer J, et al: Cytokeratin 20 in human carcinomas. A new histodiagnostic marker detected by monoclonal antibodies. *Am J Pathol* 140:427-447, 1992
56. Moll R, Pitz S, Levy R, et al: Complexity of expression of intermediate filament proteins, including glial filament protein, in endometrial and ovarian adenocarcinomas. *Hum Pathol* 22:989-1001, 1991
57. Mosny DS, Herholz J, Degen W, et al: Immunohistochemical investigations of steroid receptors in normal and neoplastic squamous epithelium of the uterine cervix. *Gynecol Oncol* 35:373-377, 1989
58. Nagle RB, Clark VA, McDaniel KM, et al: Immunohistochemical demonstration of keratins in human ovarian neoplasms. A comparative method. *J Histochem Cytochem* 31:1010-1014, 1983
59. Nagle RB, Lucas DO, McDaniel KM, et al: New evidence linking mammary and extramammary Paget cells to a common cell phenotype. *Am J Clin Pathol* 83:431-438, 1985
60. Navarro D, Cabrera JJ, Leon L, et al: Endometrial stromal sarcoma expression of estrogen receptors, progesterone receptors and estrogen-induced srp27 (24K) suggests hormone responsiveness. *J Steroid Biochem Mol Biol* 41:589-596, 1992
61. Neunteufl W, Breitenacker G: CA 19-9, CA 125 and CEA in the endometrial mucosa during the menstrual cycle, in atypical hyperplasia and endometrial carcinoma. *Cancer Lett* 48:77-83, 1989
62. Norton AJ, Thomas JA, Isaacson PG: Cytokeratin-specific monoclonal antibodies are reactive with tumours of smooth muscle derivation. An immunocytochemical and biochemical study using antibodies to intermediate filament cytoskeletal proteins. *Histopathol* 11:487-499, 1987
63. Puts J, Moesker O, Aldeweireldt J, et al: Application of antibodies to intermediate filament proteins in simple and complex tumors of the female genital tract. *Int J Gynecol Pathol* 6:257-274, 1987
64. Raju GC: Expression of the cytokeratin marker CAM 5.2 in cervical neoplasia. *Histopathol* 12:437-443, 1988
65. Ramaekers F, van Nickerk C, Poels L, et al: Use of monoclonal antibodies to keratin 7 in the differential diagnosis of adenocarcinomas. *Am J Pathol* 136:641-655, 1990
66. Ramaekers FC, Puts JJ, Kenemans P, et al: Use of intermediate filament antibodies in the differential diagnosis of gynecological neoplasia. *Eur J Obstet Gynecol Reprod Biol* 19:347-353, 1985
67. Ramaekers FC, Verheijen RH, Moesker O, et al: Mesodermal mixed tumor. Diagnosis by analysis of intermediate filament proteins. *Am J Surg Pathol* 7:381-385, 1983
68. Runowicz CD, Nuchtern LM, Braunstein JD, et al: Heterogeneity in hormone receptor status in primary and metastatic endometrial cancer. *Gynecol Oncol* 38:437-441, 1990

69. Scambia G, Panici PB, Baiocchi G, et al: Steroid hormone receptors in carcinoma of the cervix: Lack of response to an antiestrogen. *Gynecol Oncol* 37:323-326, 1990
70. Smedts F, Ramaekers F, Robben H, et al: Changing patterns of keratin expression during progression of cervical intraepithelial neoplasia. *Am J Pathol* 136:657-668, 1990
71. Smedts F, Ramaekers F, Troyanovsky S, et al: Keratin expression in cervical cancer. *Am J Pathol* 141:497-511, 1992
72. Smedts F, Ramaekers F, Troyanovsky S, et al: Basal-cell keratins in cervical reserve cells and a comparison to their expression in cervical intraepithelial neoplasia. *Am J Pathol* 140:601-612, 1992
73. Szpak CA, Soper JT, Thor A, et al: Detection of adenocarcinoma in peritoneal washings by staining with monoclonal antibody B72.3. *Acta Cytol* 33:205-214, 1989
74. Thor A, Viglione MJ, Muraro R, et al: Monoclonal antibody B72.3 reactivity with human endometrium: A study of normal and malignant tissues. *Int J Gynecol Pathol* 6:235-247, 1987
75. Tosi P, Sforza V, Santopietro R: Estrogen receptor content, immunohistochemically determined by monoclonal antibodies, in endometrial stromal sarcoma. *Obstet Gynecol* 73:75-78, 1989
76. Ueda G, Yamasaki M: Neuroendocrine carcinoma of the uterus. *Curr Topics Pathol* 85:309-335, 1992
77. van Niekerk CC, Ramaekers FC, Hanselaar AG, et al: Changes in expression of differentiation markers between normal ovarian cells and derived tumors. *Am J Pathol* 142:157-177, 1993
78. Viale G, Gambacorta M, Dell'Orto P, et al: Coexpression of cytokeratins and vimentin in common epithelial tumors of the ovary: An immunocytochemical study of eighty-three cases. *Virchows Arch A Pathol Anatomy Histopathol* 413:91-101, 1988
79. Younes M, Katikaneni P, Lechago L, et al: HAM56 antibody: A tool in the differential diagnosis between colorectal and gynecological malignancy. *Mod Pathol* 7:396-400, 1994
80. Zirker TA, Silva EG, Morris M, et al: Immunohistochemical differentiation of clear-cell carcinoma of the female genital tract and endodermal sinus tumor with the use of alpha-fetoprotein and Leu-M1. *Am J Clin Pathol* 91:511-514, 1989

Address reprint requests to

Jay H. Beckstead, MD
 Department of Pathology, L113
 Oregon Health Sciences University
 3181 SW Sam Jackson Park Road
 Portland, OR 97201

The
 improve
 of comed
 ing ovar
 It broug
 that had
 screening
 Cancer 9
 to addre
 National
 ence on
 late data
 stage ep
 events h
 the relat
 with the
 technolo
 mortality
 the prec
 cancers;
 tional tre
 alized th

From the
 Oregon

CLINICS I

VOLUME 15